

Clinical Quiz #24

A 3-year-old boy with a history of coin ingestion. Endoscopy shows:



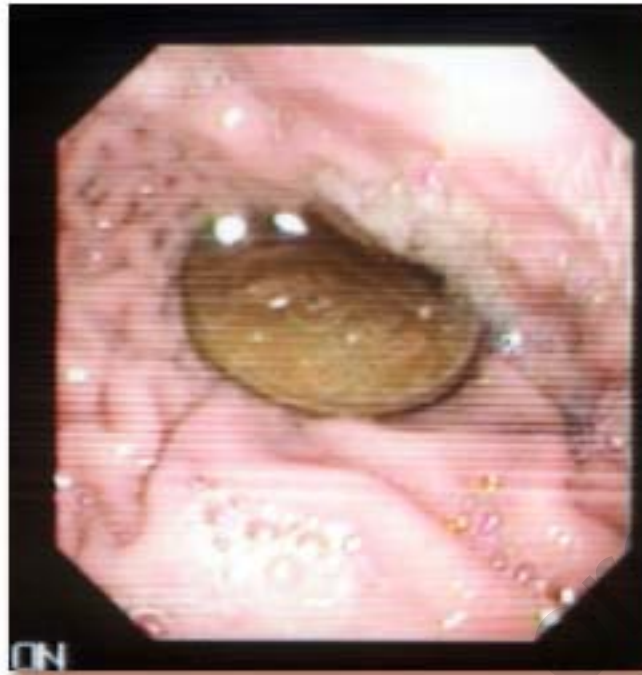

How long can we wait without endoscopic intervention?

[Click for answers](#)

Contributed by Nuthapong Ukarapol, Chiang Mai University

## Clinical Quiz # 24

**Diagnosis: Coin ingestion in the stomach.** If the coin does not pass into the small bowel in 4 weeks, it may be endoscopically removed.

Pthaigastro.org